



Figure 1. a Preoperative View of the Patient.
b. Preoperative Planning of the Perforator Flap
c. Intraoperative View of the Patient.
d. Six- Month Post-Operative View of the Patient Following 'Multiple Z-Plasty Release'.



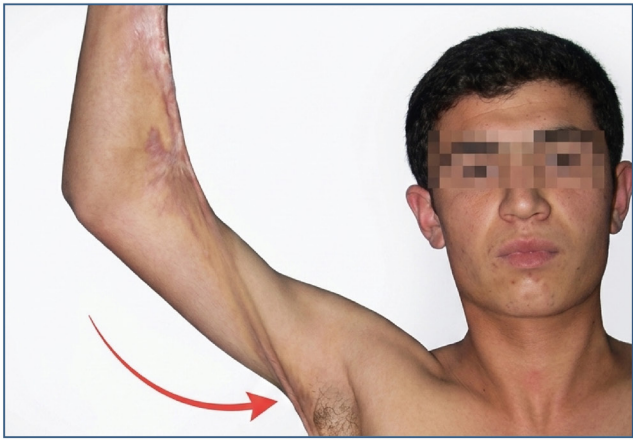

A



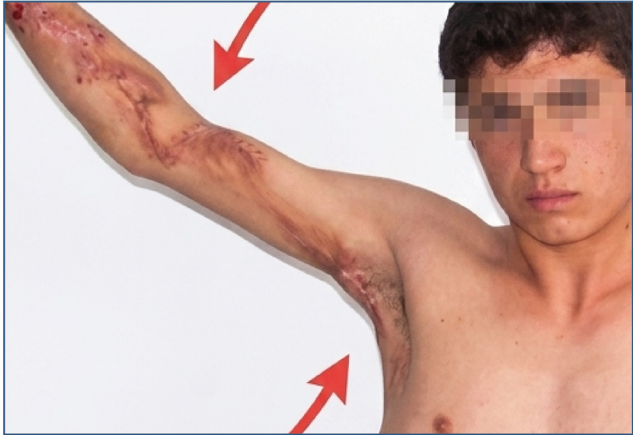

B

Figure 2. a. Preoperative View of the Patient
b. Six- Month Post-Operative View of the Patient.



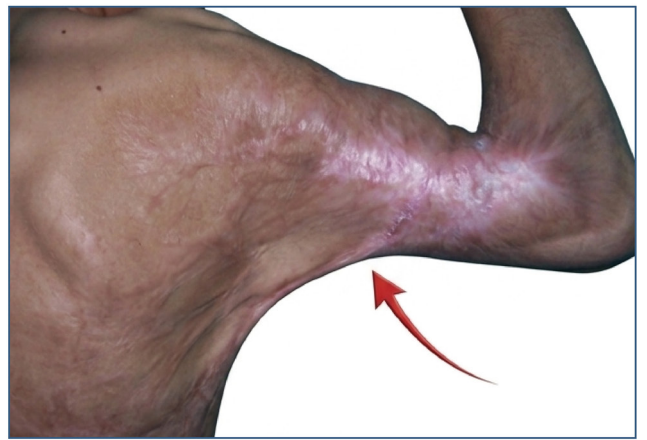

A



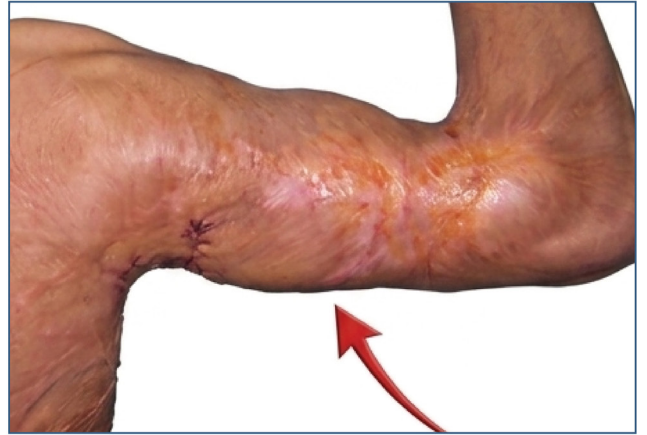

B

Figure 3. a. Perioperative Photo of the Patient.
b. Six-Month Postoperative View of the Patient After 'Five-Flap Release'.